

Case report special

Transrectal ultrasonographic diagnosis of jejunoileal intussusception in a cow

Tolga Karapinar and Mustafa Kom

Faculty of Veterinary Medicine, Firat University, 23119, Elazig, Turkey

Corresponding author: Tolga Karapinar. Tel: +90 0 424 237 00 00 (ext: 3872)

Email: tolgakarapinar@yahoo.com

Irish Veterinary Journal Volume 60 Number 7, 422-424, 2007

Intussusception is defined as the invagination of a portion of bowel into the lumen of the adjacent segment of bowel (Smith, 1985). Intussusception, one of the causes of intestinal obstruction, is not a common gastrointestinal condition in cattle (Pearson and Pinsent, 1977; Smith, 1985; Smith, 1990) and is usually seen in calves less than two months old (Constable *et al.*, 1997). The cause of an intussusception is often unknown but any condition that alters intestinal motility has been implicated (Aytug, 1991; Constable *et al.*, 1997). It is suggested that intussusception can represent a diagnostic challenge in cattle medicine. History, clinical and clinicopathologic examinations are important in the diagnosis of intussusception (Constable, *et al.*, 1997; Smith, 1984). Although ultrasonography has been commonly used as a diagnostic tool to detect internal diseases of large animals, there is limited ultrasonographic data demonstrating intussusceptions in cattle (Braun *et al.*, 1995; Edens *et al.*, 1996; Braun, 2003). This case report describes a small intestinal intussusception in a cow and the transrectal ultrasonographic view of the lesion.

In November 2005, a four-year-old, non-pregnant Simmental cow, with a history of anorexia, colic and a lack of defaecation was submitted to the clinic after two days without treatment. Values for rectal temperature, pulse and respiratory rate were 38.2 °C, 100 beats/minute and 20 breaths/minute, respectively. Ruminant contractions were markedly reduced (two contractions every five minutes). The cow showed mild abdominal pain. Auscultation with percussion over the right flank was negative and abdominal distention was not evident. Rectal examination revealed the presence of a firm mass on the left of the median line and cranial to the pelvis. There was no faecal material in rectum. No distended loops of small intestine were palpable on rectal examination. The firm mass was examined using an 8-MHz rectal transducer (100 Falco, Pie Medical). The transducer was placed in a rectal palpation sleeve containing transducer coupling gel and inserted per rectum. The longitudinal ultrasound view of the firm mass revealed several echogenic parallel densities with a hypoechoic central core representing the intestinal lumen of the intussusception (**Figure 1**). Ultrasonographic examination of the right flank failed to reveal dilated loops of small

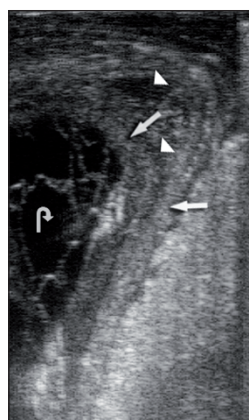

Figure 1: The ultrasonographic appearance of the intussusception. This sonogram was obtained transrectally with an 8-MHz rectal transducer. Mildly echogenic densities represent bowel walls (arrows). Hypoechoic areas among the echogenic linear densities probably represent oedema (arrowheads). The hypoechoic central core indicates the intestinal lumen of the intussusception (curved arrow).

intestine.

The cow was slightly dehydrated. Haematocrit value, total serum protein and fibrinogen concentrations were 36% (reference range 24-46%), 7 g/dl (reference range 6.7-7.5 g/dl), and 600 mg/dl (reference range 100-600 mg/dl), respectively. Clinical pathology revealed that there was a mild hyperglycemia (5.1645 mmol/L; reference range 2.4975-4.1625 mmol/L), hypocalcaemia (1.675 mmol/L; reference range 2.425-3.1 mmol/L) and a slight hypochloraemia (93 mmol/L; reference range 97-111 mmol/L). Serum urea, creatinine, potassium and sodium concentrations were all within the normal range.

Based on the history and the results of physical, ultrasonographic and biochemical examination, a tentative diagnosis of intussusception was made and the cow was submitted for surgery. Surgery was performed by a right flank laparotomy with the cow in a standing position, under local infiltration analgesia using 2% lidocaine hydrochloride (Vilcain; Vilsan, Ankara, Turkey). The intussusception was found. However, it could not be reduced by manual traction. An end-to-end anastomosis was performed following the jejunoileal resection. Postoperative therapy included 0.9 % sodium chloride (10 L iv, daily) (Eczacibasi-Baxter, Istanbul, Turkey) for two days and penicillin (Strepto-Veticilline; Eczacibasi-Baxter, Istanbul, Turkey) for five days. The cow became appetent one day post surgery and made steady improvement over the following ten days. The resected bowel segment (**Figure**

2) was placed in formalin for subsequent histopathological examination. Histopathological examination confirmed that the intussusceptum was distal jejunum and that the intussusciens was ileum.



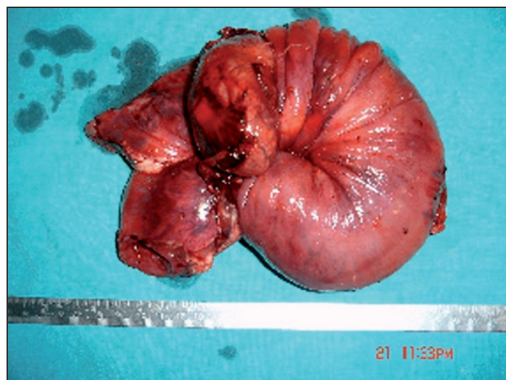

Figure 2: The view of the resected bowel segment.

Different types of intussusception have been recognised in cattle such as enteric, ileoileal, ileocecolic, cecocolic and colocolic. Among these types, the enteric type of intussusception which occurs with invagination of one segment of the small intestine into another (usually distal jejunum or the ileum), is the most common form in cattle (Pearson, 1971; Constable *et al.*, 1997). Enteric intussusception was diagnosed in this case. Although the majority of intussusceptions are idiopathic, intussusception may result from enteritis, intestinal parasitism, abrupt dietary changes, drug-induced changes in intestinal motility, mural or luminal intestinal lesions and foreign bodies (Ein and Stephens, 1971; Pearson, 1971; Robertson, 1979; Lewis and Ellison, 1987; Ford *et al.*, 1990; Constable *et al.*, 1997). The prevalence of enteric intussusception in cattle has been attributed to the length and mobility of the jejunal mesenteric attachments, especially the distal third (Smith, 1985). Based on history, clinical examination findings on laparotomy and pathological findings, the cause of intussusception couldn't be determined in this case.

Classic signs of intussusception are, initially, either chronic low grade pain or acute signs of abdominal pain, followed by progressive inappetence, abdominal distention, a reduction in faecal volume and lethargy (Smith, 1980). The cow showed slight signs of colic, anorexia, lack of defaecation and lethargy but no abdominal distention. In the diagnosis of small intestinal obstruction, rectal palpation is considered valuable. Although intussusception is palpable in only a minority of affected adult cattle (23%), distended loops of small intestine are palpable per rectum in 50% of cases with intussusception (Constable, *et al.*, 1997). In this case, while the intussusception was diagnosed on the rectal examination, neither rectal palpation nor ultrasonographic examination of the right flank revealed distended loops of small intestine.

The transabdominal ultrasonographic pattern of an intussusception in cross-section has been described as 'bowel within bowel', a 'bull's eye' lesion, 'target pattern'

or as a multiple layered, 'onion ring-type' mass with varying echogenicities (Bernard *et al.*, 1989; Braun, 2003). In longitudinal section, the typical lumen-within-a-lumen can be clearly identified and has been described as a 'sandwich' configuration (Braun, 2003). Abdominal ultrasonography was attempted using a 3.5 MHz curved array with a maximal penetration depth of 17cm, but the lesion could not be imaged probably because of the depth of the lesion.

Transrectal ultrasonography has also been employed to diagnose intussusceptions in equine medicine. The transrectal ultrasonographic pattern associated with the intussusception varies in respect to transducer placement. It has been suggested that while the target-like configuration is obtained on a transverse section of intussusception, longitudinal ultrasound views of the intussusception reveals several echogenic parallel densities and a hypoechoic core (Edens *et al.*, 1996). In the present case, there were several echogenic parallel densities with a hypoechoic central core representing the intestinal lumen of the intussusception. Moreover, hypoechoic densities were evident in parallel with hyperechoic areas. The transrectal ultrasonographic findings of the case are similar to those described by Edens *et al.* (1996). The hyperechoic densities indicate the bowel walls. Hypoechoic parallel linear densities interspersed among hyperechoic areas probably correspond to oedema. Lack of faecal output, signs of abdominal pain, the palpation of a firm mass on rectal examination and especially the transrectal ultrasonographic pattern of the lesion led to the suspect diagnosis of intussusception requiring immediate exploratory laparotomy. Small intestinal intussusceptions are surgically repaired by means of resection and end-to-end anastomosis in both cattle and horses (Bernard *et al.*, 1989; Constable *et al.*, 1997; Dabak *et al.*, 2001; Fontaine-Rodgers and Rodgers, 2001), because end-to-end anastomosis causes less chance of stricture formation and leakage (Constable *et al.*, 1997). This technique was preferred in this cow and no complications were observed. In conclusion, transrectal ultrasonography can be a valuable diagnostic tool in cattle that have a palpable mass on rectal examination.

Acknowledgements

We express our deep appreciation to Associate Professor Murat Dabak and Professor M. Resat Ozercan.

References

- Aytug, C.N. (1991). *Sigir Hastalıkları*. Istanbul: Tumvet.
- Bernard, W.V., Reef V.B., ReimeR J.M., Humber, K.A. and Orsini, J.A. (1989). Ultrasonographic diagnosis of small-intestinal intussusception in three foals. *Journal of the American Veterinary Medical Association* **194**: 395-397.
- Braun, U. (2003). Ultrasonography in gastrointestinal disease in cattle. *The Veterinary Journal* **166**: 112-124.
- Braun, U., Pusterla, N. and Wild, K. (1995). Ultrasonographic findings in 11 cows with a hepatic abscess. *Veterinary Record*. **137**: 284-290.
- Constable, P.D., StJean, G., Hull, B.L., Rings, D.M., Morin, D.E. and

- Nelson, D.R. (1997). Intussusception in cattle: 336 cases (1964-1993). *Journal of the American Veterinary Medical Association* 210: 531-536.
- Dabak, M., Unsaldi, E. and Gul, Y. (2001). Diagnosis and treatment of intussusception in a cow. *Turkish Journal of Veterinary Animal Science* 25: 387-389.
- Edens, L.M., White, N.A., Dabareiner, R.M. and Sullins, K.E. (1996). Transrectal ultrasonographic diagnosis of an ileocaecal intussusception in a horse. *Equine Veterinary Journal* 28: 81-83.
- Ein, S.H. and Stephens C.A. (1971). Intussusception: 354 cases in 10 years. *Journal of Pediatric Surgery* 6: 16-27.
- Fontaine-Rodgers, G. and Rodgers, D.H. (2001). Diagnosis of small intestinal intussusception by transabdominal ultrasonography in 2 adult horses. *Canadian Veterinary Journal* 42: 378-380.
- Ford, T.S., Freeman, D.E., Ross, M.W., Richardson, D.W., Martin, B.B. and Madison, J.B. (1990). Ileocecal intussusception in horses: 26 cases (1981-1988). *Journal of the American Veterinary Medical Association* 196: 121-126.
- Lewis, D.D. and Ellison, G.W. (1987). Intussusceptions in dogs and cats. *Compendium on Continuing Education for the Practicing Veterinarian* 9: 523-533.
- Pearson, H. and Pinsent, H.J. (1977). Intestinal obstruction in cattle. *Veterinary Record*. 101: 162-166.
- Smith, D.F. (1980). Intussusception in adult cattle. *Compendium on Continuing Education for the Practicing Veterinarian – Large Animal Supplements* 11: S49-S53.
- Smith, D.F. (1984). Bovine intestinal surgery: Part 3. *Modern Veterinary Practice* 65: 909-912.
- Smith, D.F. (1985). Bovine intestinal surgery: Part 5. *Modern Veterinary Practice* 66: 405-409.
- Smith D.F. (1990). Surgery of the bovine small intestine. *Veterinary Clinics of North America Food Animal Practice* 6: 449-60.
- Pearson, H. (1971). Intussusception in cattle. *Veterinary Record* 89: 426-437.
- Robertson, J.T. (1979). Differential diagnosis and surgical management of intestinal obstruction in cattle. *Veterinary Clinics of North America Large Animal Practice* 1: 377-394.

Vaginal fibrosarcoma in a cow

B. Musal, P. Ulutas, A. Aydogan

Faculty of Veterinary Medicine, Adnan Menderes University, Isikli – Aydin, Turkey

Corresponding author: B. Musal. Tel: +90 256 247 0700

Email: bmusal@adu.edu.tr

Irish Veterinary Journal Volume 60 Number 7, 424-425, 2007

Vaginal fibrosarcomas are unusual mesenchymal tumours in cows. This report describes the clinical investigation, gross and histopathological findings, surgical treatment and postoperative course of a vaginal fibrosarcoma in a cow.

Fibropapillomas are the most commonly encountered type of tumours in the vagina and vulva of the cow. They are usually pedunculated and can be removed surgically. Although they do not cause infertility, they may be associated with dystocia (Noakes, 1996). Besides fibropapillomas, cases of squamous cell carcinoma, leiomyoma, fibroma, haemangioma, leiomyosarcoma and melanoma have also been reported in the vagina and vulva of cows (Yeruham et al., 1999). Fibrosarcomas can be found in any location of the body. However, they are unusual mesenchymal tumours of the bovine vagina (Kokuuslu et al., 1980; Devci et al., 1988; Moulton, 1990). Fibromas, fibro-papillomas and fibrosarcomas have been reported as mushroom-shaped growths, and can be attached either by a broad base or by a long pedicle that allows part of the tumour to protrude from the vulva (Yeruham et al., 1999).

An eight-year-old Holstein Freisian cow was admitted for the evaluation of a pedunculated vaginal mass that was attached to the right lateral vaginal wall and partially protruded from the vagina (Figure 1). The mass had a wet surface with a mucoid, sanguinous discharge. Appetite was normal and the general physical examination revealed no other abnormalities.

Haematological examination prior to surgery revealed a leucocytosis. The total WBC count was elevated to 16.1 cells/ μ L (range 4-12), with a high neutrophil count of 8090 cells/ μ L (range 600-4000) and a lymphocyte count at the high end of physiological normal (7490 cells/ μ L; range 2500-7500). Other parameters, such as RBC, HGB and HCT were slightly below physiological range, which may be an indicator of mild anaemia due to the continuous haemorrhagic discharge from the mass. Serum biochemistry showed minor increases in ALT and creatinine but AST, total protein, triglycerides, phosphorus and AST were all within the normal range.

The cow was restrained and the tail bandaged. Local epidural anaesthesia was performed with the administration of 8ml of 2% lidocaine (Jetokain; Adeka, Turkey). Additional local infiltration anaesthesia, within the vaginal mucosa surrounding the pedicle of the tumoral mass, was performed with the same anaesthetic agent using a volume of approximately 15-20ml. Following anaesthesia, the vulva was retracted from either side with uterine forceps and the mass was revealed. An oval incision was made on the mucoasal surface at a distance of approximately 2cm from the margin of the mass. The total length of incision was 15cm. Following this, blunt dissection with scissors was used to increase the depth of the incision without interfering with the edge of the mass. The major blood vessels were ligated where necessary. The defect created after the removal of the